

PRESS RELEASE

Geneva | 9 August 2023



Tau-PET:

patients

a window

into the future

of Alzheimer's

WARNING: embargoed until 9 August 2023, 11:00 GMT

Alzheimer's disease, one of the most common neurodegenerative diseases, leads to progressive loss of memory and autonomy. It is characterised by the accumulation of neurotoxic proteins in the brain, namely amyloid plaques and tau tangles. Due to the silent development of pathology over decades, very early diagnosis is of utmost importance to be able to take action as early as possible in the disease process. A team from the University of Geneva (UNIGE) and the Geneva University Hospitals (HUG) has demonstrated that tau PET - a novel imaging technique for visualising the tau protein - can predict cognitive decline in patients much better than the imaging techniques normally used. These results, published in Alzheimer's & Dementia: The Journal of the Alzheimer's Association, argue in favour of the rapid introduction of tau PET into the clinical routine to provide patients with early and individualised solutions.

A UNIGE-HUG team demonstrates the value of imaging to detect the presence of tau protein in the brain to predict cognitive decline due to Alzheimer's disease.

Today, one of the main diagnostic tools for Alzheimer's disease is positron emission tomography (PET), an imaging technique in which tracers are injected to visualise specific pathological processes in the brain. "PET involves injecting patients with low-level radioactive tracers that disappear within a few hours. They are designed to bind to the human molecules that we want to detect, making them visible with the PET tomographs," explains Valentina Garibotto, Associate Professor in the Department of Radiology and Medical Informatics at UNIGE Faculty of Medicine and Head Physician in the Division of Nuclear Medicine and Molecular Imaging at the HUG, who directed this research.

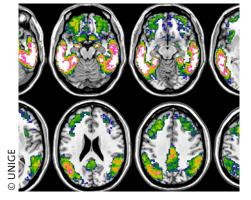

"Specific tracers for amyloid exist since two decades, and tracers to monitor glucose metabolism, which indicates the brain's ability to use its energy resources correctly, have long existed. However, Alzheimer's disease is complex and these two techniques are not enough to provide all the answers."

Tau imaging with 18F-Flortaucipir PET in Alzheimer's disease. The figure shows a prototypical tau accumulation pattern, obtained by comparing tau load of patients with Alzheimer's disease vs healthy controls. The blue-to-white color scale indicates more pronounced tau loads, with pink-white areas representing those with the highest accumulation.

Comparing imaging techniques

Flortaucipir is a radiotracer that binds to the tau protein. It was developed by a pharmaceutical company and approved by the Food and Drug Administration (FDA) in 2020. It allows the detection of tau accumulation as well as its distribution in the brain to precisely assess its role in the clinical manifestation of the disease. Scientists from the UNIGE and the HUG wanted to determine which imaging modality - amyloid PET, glucose metabolism PET, or tau PET - would best predict future cognitive decline due to Alzheimer's disease. Around 90 participants were recruited at the HUG Memory Centre.

High resolution pictures

"Our results show that while the various PET measures were all associated with the presence of cognitive symptoms, confirming their role as strong indicators of Alzheimer's disease, tau PET was the best to predict the rate of cognitive decline, even in individuals with minimal symptoms," summarises Cecilia Boccalini, a PhD student in Professor Garibotto's team and first author of this study.

contact

Valentina Garibotto

Associate Professor Department of Radiology and Medical Informatics Faculty of Medicine UNIGE

Head
Division of Nuclear Medicine
and Molecular Imaging
HUG

+41 22 372 72 52 Valentina.Garibotto@hcuge.ch

Cecilia Boccalini

PhD student
Department of Radiology
and Medical Informatics
Faculty of Medicine
UNIGE

Cecila.Boccalini@unige.ch

DOI: 10.1002/alz.13355

Detecting individual variations

Amyloid plaques are not necessarily accompanied by cognitive or memory loss. However, the presence of tau goes hand in hand with clinical symptoms. Its absence or presence is the main determinant of whether a patient's condition remains stable or deteriorates rapidly. It has been more difficult to develop imaging techniques to visualise tau, mainly because of its lower concentration and particularly complex structure.

"This breakthrough is crucial for better management of Alzheimer's disease. Recently, drugs targeting amyloid have shown positive results. New drugs targeting the tau protein also look promising. By detecting the pathology as early as possible, before the brain is further damaged, and thanks to new treatments, we hope to be able to make a greater impact on patients' future and quality of life," Valentina Garibotto points out. "Similarly, we are beginning to map the distribution of tau in order to understand how its location in the different regions of the brain influences symptoms." Indeed, the causes and different stages of the disease are proving to be much less uniform than previously thought, and individual susceptibility to the same phenomena needs to be better understood.

These results are a strong argument in favour of incorporating tau PET into the routine clinical evaluation, to assess individual prognosis and select the most appropriate therapeutic strategy for each patient.

UNIVERSITÉ DE GENÈVE Communication Department

24 rue du Général-Dufour CH-1211 Geneva 4

> Tel. +41 22 379 77 17 media@unige.ch www.unige.ch